white LEDs can be an effective tool for analyzing skin status in certain dermatologic diseases. The results showed that dryness and skin conductance values had significant correlations with some L\*, a\*, and b\* with green LED and with disease severity in atopic dermatitis, rosacea, and xerotic dermatitis. CIELAB values from PPL with green LED correlated more than with white LED with regard to skin characteristics. When properly applied, an analytic technique using PPL images with green LED can be utilized for evaluation of various skin diseases and skin characteristics.

# <u>ACKNO</u>WLEDGMENT

This work was supported by the Korea Research Foundation Grant funded by the Korean Government (NRF-2012R1A1A2044700).

### **REFERENCES**

 Ahn HH, Kim SN, Kye YC. Digital camera images obtained using a light-emitting diode illuminator and their dermatological applications. Skin Res Technol 2006;12:11-17.

- Bae EJ, Seo SH, Kye YC, Ahn HH. A quantitative assessment of the human skin surface using polarized light digital photography and its dermatologic significance. Skin Res Technol 2010;16:270-274.
- Kim DH, Choi JE, Ryu HJ, Seo SH, Kye YC, Ahn HH. Analytic parallel-polarized light imaging technique using various light-emitting diodes: a comparison with skin conductance values. Skin Res Technol 2015;21:158-163.
- Jennings MB, Alfieri D, Ward K, Lesczczynski C. Comparison of salicylic acid and urea versus ammonium lactate for the treatment of foot xerosis. A randomized, double-blind, clinical study. J Am Podiatr Med Assoc 1998;88:332-336.
- Rizova E, Kligman A. New photographic techniques for clinical evaluation of acne. J Eur Acad Dermatol Venereol 2001;15 Suppl 3:13-18.
- Phillips SB, Kollias N, Gillies R, Muccini JA, Drake LA.
  Polarized light photography enhances visualization of inflammatory lesions of acne vulgaris. J Am Acad Dermatol 1997;37:948-952.
- Rim JH, Jo SJ, Park JY, Park BD, Youn JI. Electrical measurement of moisturizing effect on skin hydration and barrier function in psoriasis patients. Clin Exp Dermatol 2005;30:409-413.

http://dx.doi.org/10.5021/ad.2016.28.2.245

# Periorbital Lipogranuloma after Autologous Fat Injection for Forehead Augmentation

Hyun Soo Lee, You Chan Kim

Department of Dermatology, Ajou University School of Medicine, Suwon, Korea

#### Dear Editor:

Autologous fat injection (AFI) for facial augmentation has become a popular cosmetic procedure at local plastic surgery clinics. It is considered safe, with no severe adverse reactions, compared with synthetic filler injection. However, we encountered a patient with a periorbital lipogranuloma, a rare side effect of AFI for forehead augmentation. A 46-year-old woman presented with swelling on the left

Received March 4, 2015, Revised April 9, 2015, Accepted for publication April 9, 2015

Corresponding author: You Chan Kim, Department of Dermatology, Ajou University School of Medicine, 164 WorldCup-ro, Yeongtong-gu, Suwon 16499, Korea. Tel: 82-31-219-5190, Fax: 82-31-219-5189, E-mail: maychan@ajou.ac.kr

This is an Open Access article distributed under the terms of the Creative Commons Attribution Non-Commercial License (http://creativecommons.org/licenses/by-nc/4.0) which permits unrestricted non-commercial use, distribution, and reproduction in any medium, provided the original work is properly cited.

Copyright @ The Korean Dermatological Association and The Korean Society for Investigative Dermatology

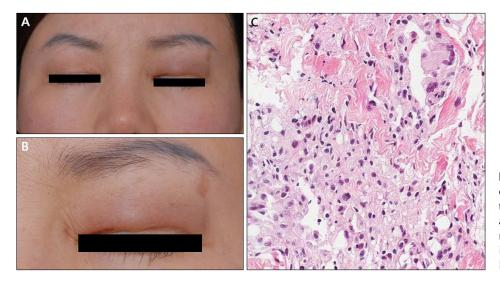

**Fig. 1.** (A, B) Erythematous swelling on the left upper eyelid. (C) Histopathologically, a foreign body reaction with lipid vacuoles, multinucleated giant cells, and fibrosis is observed at the subcutaneous layer (H&E,  $\times$ 200).

upper eyelid that was present for 3 weeks. She had received cosmetic AFI on her forehead at local plastic surgery clinics twice, 7 and 4 months previously. She stated that fat was harvested from her thighs during the first injection and stored frozen for the second injection. On physical examination, erythematous swelling with a palpable mass was noted on the left upper eyelid (Fig. 1A, B). Histopathologically, a foreign body reaction with lipid vacuoles, multinucleated giant cells, and fibrosis was observed in the subcutaneous layer (Fig. 1C). The patient was diagnosed with lipogranuloma following AFI for forehead augmentation and referred to the department of plastic surgery for surgical removal.

Autologous fat is an easily accessible, renewable resource that can be harvested from multiple sites with little morbidity. When transferred to recipient site, autologous fat serves as a non-allergenic, well-tolerated, supple implant material<sup>1</sup>. Also, it does not have the potential risks of allogeneic fillers. Complications of AFI include visible lump, uneven contour, and hematoma. Rare, serious, and potentially fatal complications, such as skin necrosis, infection, central retinal artery occlusion, and cerebral infarction, have also been reported<sup>2</sup>. Granuloma formation is a well-known complication after synthetic filler injection, with 0.01% ~0.1% incidence<sup>3</sup>. However, it occurs less frequently after AFI and is usually at the injection site. Lipogranuloma on the eyelid following AFI of the forehead has rarely been described.

AFI generally requires repeated injections because of the high rate of volume loss, which is up to 70% after fat transfer<sup>4</sup>. To avoid repeated harvesting, cryopreservation of harvested fat at  $-20^{\circ}$ C is widely performed<sup>3</sup>. During cryopreservation, ice crystals form inside the adipocytes, causing viability loss. Nonviable adipocytes may illicit a

foreign body reaction and failure of engraftment<sup>2,3</sup>. In the case series of Sa et al.<sup>3</sup>, 7 of 9 patients developed lipogranuloma after the second injection using cryopreserved autologous fat.

The characteristic location of the lipogranulomas, the upper eyelid, is ascribed to the musculo-aponeurotic system. The galea is connected to the retro-orbicularis fascia to facilitate mobility of the frontalis muscle in the forehead. Therefore, fat injected into the forehead could move down to the upper eyelid along the galea. This could be exacerbated by gravity, massage, or facial muscle movement<sup>2,3</sup>.

Conservative treatments, such as cooling with ice, anti-inflammatory drugs, topical and intralesional steroids, diuretics, and antibiotics may have some therapeutic effects. However, in most cases, surgical excision is needed<sup>2,5</sup>.

To our knowledge, only 13 cases of periorbital lipogranuloma after AFI for forehead augmentation have been reported in ophthalmology and plastic surgery literature. None have been reported in the dermatologic literature. Dermatologists should know that, periorbital lipogranuloma can occur after AFI for forehead augmentation.

## **REFERENCES**

- Paik JS, Cho WK, Park GS, Yang SW. Eyelid-associated complications after autogenous fat injection for cosmetic forehead augmentation. BMC Ophthalmol 2013;13:32.
- Park YR, Choi JA, La TY. Periorbital lipogranuloma after cryopreserved autologous fat injection at forehead: unexpected complication of a popular cosmetic procedure. Can J Ophthalmol 2013;48:e166-e168.
- 3. Sa HS, Woo KI, Suh YL, Kim YD. Periorbital lipogranuloma: a previously unknown complication of autologous fat

- injections for facial augmentation. Br J Ophthalmol 2011;95: 1259-1263.
- 4. Coleman SR. Structural fat grafts: the ideal filler? Clin Plast
- Surg 2001;28:111-119.
- 5. Park JW. Ocular swelling after forehead fat graft. Arch Aesthetic Plast Surg 2014;20:85-91.

http://dx.doi.org/10.5021/ad.2016.28.2.247

# Cutaneous Metastasis of Giant Cell-Rich Osteosarcoma

Ji Yoon Choo, Ji Hyun Lee, Jun Young Lee, Young Min Park

Department of Dermatology, Seoul St. Mary's Hospital, College of Medicine, The Catholic University of Korea, Seoul, Korea

#### Dear Editor:

Cutaneous metastasis from osteosarcoma is exceedingly rare, with only 11 cases reported in the literature<sup>1</sup>. Giant cell-rich osteosarcoma is a rare variant of osteosarcoma, accounting for  $1\% \sim 3\%$  of conventional osteosarcomas<sup>2</sup>.

Herein, we present the rare case of a patient with cutaneous metastasis of giant cell-rich osteosarcoma, which closely resembled a giant cell tumor. Owing to the different prognoses and treatment strategies for these tumors, it is important to ensure that the correct differential diag-

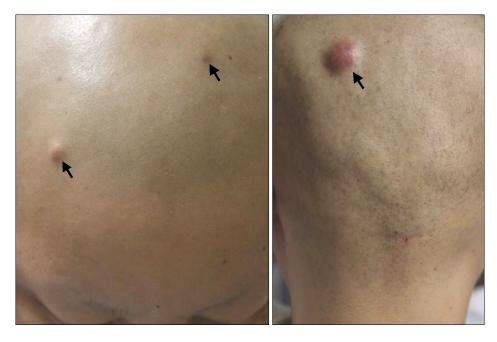

**Fig. 1.** Three 5 to 12-mm, flesh-toned to erythematous, firm nodules on the scalp (arrows).

Received December 10, 2014, Revised March 20, 2015, Accepted for publication April 14, 2015

Corresponding author: Young Min Park, Department of Dermatology, Seoul St. Mary's Hospital, College of Medicine, The Catholic University of Korea, 222 Banpo-daero, Seocho-gu, Seoul 06591, Korea. Tel: 82-2-2258-6223, Fax: 82-2-599-9950, E-mail: yymmpark6301@hotmail.com

This is an Open Access article distributed under the terms of the Creative Commons Attribution Non-Commercial License (http://creativecommons.org/licenses/by-nc/4.0) which permits unrestricted non-commercial use, distribution, and reproduction in any medium, provided the original work is properly cited.

Copyright © The Korean Dermatological Association and The Korean Society for Investigative Dermatology