Original Article



OPEN ACCESS

Received: Dec 15, 2015 Revised: Mar 7, 2016 Accepted: Apr 27, 2016

Correspondence to Hee-Sug Ryu

Gynecologic Cancer Center, Department of Obstetrics and Gynecology, Ajou University School of Medicine, 164 World cup-ro, Yeongtong-gu, Suwon 16499, Korea. E-mail: hsryu@ajou.ac.kr

Copyright © 2016. Asian Society of Gynecologic Oncology, Korean Society of Gynecologic Oncology

This is an Open Access article distributed under the terms of the Creative Commons Attribution Non-Commercial License (http:// creativecommons.org/licenses/by-nc/4.0/) which permits unrestricted non-commercial use, distribution, and reproduction in any medium, provided the original work is properly cited.

ORCID

Tae-Wook Kong http://orcid.org/0000-0002-9007-565X Suk-Joon Chang http://orcid.org/0000-0002-0558-0038 Jinoo Kim http://orcid.org/0000-0001-7238-2528 Jiheum Paek http://orcid.org/0000-0003-3964-5925 Su Hvun Kim http://orcid.org/0000-0001-5895-6564 Je Hwan Won http://orcid.org/0000-0002-5901-295X

Conflict of Interest

No potential conflict of interest relevant to this article was reported.

Risk factor analysis for massive lymphatic ascites after laparoscopic retroperitonal lymphadenectomy in gynecologic cancers and treatment using intranodal lymphangiography with glue embolization

Tae-Wook Kong,^{1,2} Suk-Joon Chang,^{1,2} Jinoo Kim,³ Jiheum Paek,^{1,2} Su Hyun Kim,¹ Je Hwan Won,³ Hee-Sug Ryu^{1,2}

¹Gynecologic Cancer Center, Ajou University School of Medicine, Suwon, Korea ²Department of Obstetrics and Gynecology, Ajou University School of Medicine, Suwon, Korea ³Department of Radiology, Ajou University School of Medicine, Suwon, Korea

ABSTRACT

Objective: To evaluate risk factors for massive lymphatic ascites after laparoscopic retroperitoneal lymphadenectomy in gynecologic cancer and the feasibility of treatments using intranodal lymphangiography (INLAG) with glue embolization.

Methods: A retrospective analysis of 234 patients with gynecologic cancer who received laparoscopic retroperitonal lymphadenectomy between April 2006 and November 2015 was done. In June 2014, INLAG with glue embolization was initiated to manage massive lymphatic ascites. All possible clinicopathologic factors related to massive lymphatic ascites were determined in the pre-INLAG group (n=163). Clinical courses between pre-INLAG group and post-INLAG group (n=71) were compared.

Results: In the pre-INLAG group (n=163), four patients (2.5%) developed massive lymphatic ascites postoperatively. Postoperative lymphatic ascites was associated with liver cirrhosis (three cirrhotic patients, p<0.001). In the post-INLAG group, one patient with massive lymphatic ascites had a congestive heart failure and first received INLAG with glue embolization. She had pelvic drain removed within 7 days after INLAG. The mean duration of pelvic drain and hospital stay decreased after the introduction of INLAG (13.2 days vs. 10.9 days, p=0.001; 15.2 days vs. 12.6 days, p=0.001). There was no evidence of recurrence after this procedure.

Conclusion: Underlying medical conditions related to the reduced effective circulating volume, such as liver cirrhosis and heart failure, may be associated with massive lymphatic ascites after retroperitoneal lymphadenectomy. INLAG with glue embolization can be an alternative treatment options to treat leaking lymphatic channels in patients with massive lymphatic leakage.

Keywords: Lymph Node Excision; Chylous Ascites; Lymphography





INTRODUCTION

Chylous or lymphatic ascites is defined as the pathologic accumulation of lymphatic fluid in the peritoneal cavity [1]. More specifically, nonmalignant ascites is categorized into two types: chylous and lymphatic, depending on the the anatomic location of lymphatic injury [1]. Lymphatic ascites can result from congenital lymphatic abnormalities, nephrotic syndrome, liver cirrhosis, and malignancy that occlude the lymphatic channels [2]. Postoperative lymphatic ascites is a rare complication, resulting from operative lymph node dissection or radiation [2]. Systematic pelvic and para-aortic lymphadenectomy is a common surgical procedure for the treatment of gynecologic malignancies. The incidence of lymphatic ascites in patients who received retroperitoneal lymphadenectomy was reported to be between 0.17% and 4% [1,3,4]. In particular, lymphatic ascites caused by retroperitoneal lymphadenectomy was associated more with para-aortic lymphadenectomy than with pelvic lymphadenectomy [4]. However, reports of massive lymphatic ascites caused by laparoscopic pelvic and para-aortic lymphadenectomy are rare.

Conservative treatment of lymphatic ascites is aimed at reducing lymph production, including low-fat diet with medium-chain triglycerides, total parenteral nutrition, octreotide, and paracentesis. With failure of conservative managements, lymphoscintigraphy and pedal or intranodal lymphangiography (INLAG) may localize the leak site and guide surgical intervention. Pedal lymphangiography (LAG) is commonly used as a means of evaluating and staging patients with disorders of the lymph nodes and lymphatic channels [5]. However, this procedure is both time-consuming and technically challenging. Several authors suggested that ultrasound-guided INLAG might be an alternative to the conventional pedal LAG [6-8]. The patients with chylothorax including iatrogenic, spontaneous, and postoperative etiologies were treated successfully using INLAG. In addition, this technique could be easily replicated by other interventional radiologist and N-butyl cyanoacrylate glue can be used to embolize the lymphatic leakage, which provides an additional mechanical obstruction. In June 2014, ultrasound-guided INLAG was first employed on a gynecologic cancer patient with massive lymphatic ascites after retroperitoneal lymphadenectomy.

To our knowledge, few reports in the English literature have evaluated risk factors of lymphatic ascites caused by laparoscopic pelvic and para-aortic lymphadenectomy. We initiated treatment of postoperative lymphatic leakage using ultrasound-guided INLAG with glue embolization. The purpose of this study was to evaluate the risk factor of massive lymphatic ascites after laparoscopic pelvic and para-aortic lymphadenectomy in patients with gynecologic cancers. In addition, we examined the feasibility of ultrasound-guided INLAG with N-butyl cyanoacrylate glue for the treatment of massive lymphatic ascites.

MATERIALS AND METHODS

Two hundred thirty-seven patients with gynecologic cancers underwent laparoscopic pelvic and para-aortic lymphadenectomy at Ajou University Hospital between April 2006 and November 2015. We excluded three patients who had a genitourinary injury during surgery, causing prolonged hospital stay. During the study period, we performed a retrospective analysis of 234 patients. Systematic pelvic and para-aortic lymphadenectomy were performed as described previously [9]. Briefly, four surgeons (HSR, SJC, JP, and TWK) performed laparoscopic/robotic pelvic and para-aortic lymphadenectomy using the same

Postoperative lymphatic ascites in gynecologic cancer



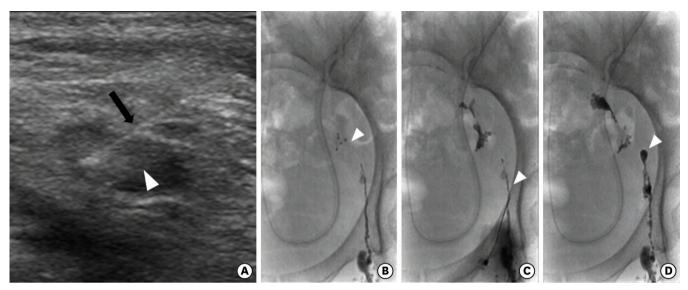

Fig. 1. (A) Ultrasound image shows the position of the needle (arrowhead) within the inguinal lymph node (arrow). Fluoroscopic images show (B) the extravasation of ethiodized oil (arrowhead), (C) the needle targeting (arrowhead), and (D) the embolization of the pelvic lymphatic leakage site using n-butyl cyanoacrylate glue (arrowhead).

surgical devices. Graspers and suction irrigator were used to separate lymph node packets. Coagulation with Harmonic Ace Curved Shears (Ethicon Endo-Surgery, Cincinnati, OH, USA) was also performed. Para-aortic lymphadenectomy up to the level of the renal vessels was performed in endometrial cancer patients with preoperative tumor grade 2 or 3, elevated cancer antigen 125 level, or deep myometrial invasion by magnetic resonance imaging as described previously [10]. Also, we performed para-aortic lymphadenectomy up to the level of the renal vessels in early stage ovarian cancer patients. Pelvic drain was routinely placed into the peritoneal cavity. The pelvic drain was removed once the drainage volume has become less than 300 mL in 24 hours. All patients signed written informed consent. Clinicopathologic data were obtained from medical records after obtaining approval from the - Institutional Review Board.

Postoperative massive lymphatic ascites was newly defined as follows: (1) the drainage fluid triglyceride content >110 mg/dL [11] and (2) the mean lymphatic leakage volume more than 500 mL/day and duration of pelvic drainage more than 4 weeks in a patient who underwent retroperitoneal lymphadenectomy despite conservative managements including a dietary modification and octreotide therapy. The patients with massive lymphatic ascites were managed with low-fat diet containing medium-chain triglycerides, fasting with total parenteral nutrition, octreotide therapy, and continuous drainage. A medium-chain triglyceride diet and total parenteral nutrition was continued for a minimum of 3 weeks. In addition, three doses of 100 µg octreotide acetate (Sandostatin, Novartis, Basel, Switzerland) were administered subcutaneously a day for a minimum of 7 days. In June 2014, we first performed INLAG with glue embolization to manage massive lymphatic ascites after failure of conservative measures. Briefly, after administration of local anesthesia, an inguinal lymph node was directly accessed using ultrasound guidance with a 22-gauge needle (Fig. 1A). Approximately 10 mL of ethiodized oil contrast medium (Lipiodol Ultra-Fluid, Laboratoire Andre Guerbet, Aulnay-sous-Bois, France) was slowly infused into the inguinal lymph node, resulting in opacification of the efferent lymphatics and leaking lymphatic channels (Fig. **1B**). If extravasation was observed during injection, a 22-gauge needle was targeted to the site of pelvic lymphatic leakage under fluoroscopic guidance (Fig. 1C). After visualization of



the pelvic lymphatic leakage, embolization of pelvic lymphatic leakage was performed using n-butyl cyanoacrylate glue (Histoacryl, B. Braun, Melsungen, Germany) (**Fig. 1D**). With no evidence of further lymphatic leakage, the procedure was terminated. The procedure time was approximately 20 to 90 minutes.

After successful treatment for massive lymphatic ascites, we hoped that ultrasound-guided INLAG with glue embolization might reduce the duration of pelvic drain and hospital stay. We suggested a new indication of INLAG with glue embolization as follows: the mean lymphatic leakage exceeding 500 mL/day 7 to 14 days after retroperitonal lymphadenectomy. We performed INLAG in 17 patients with the mean lymphatic leakage exceeding 500 mL/day 7 to 14 days after retroperitonal lymphadenectomy based on a predefined indication in our institution.

All possible clinicopathologic factors related to massive lymphatic ascites were determined in pre-INLAG group (n=163). The incidence of leg lymphedema and infected lymphocele were evaluated. The Common Terminology Criteria for Adverse Events version 4.0 (CTCAE) were used to classify leg lymphedema. An infected lymphocele is defined as a large collection of protein-rich lymphatic fluid in the pelvic cavity, causing fever and abdominal pain [12]. In addition, we compared clinical courses between pre-INLAG group (n=163) and post-INLAG group (n=71).

Normality testing (Kolmogorov-Smirnov test) was performed to evaluate whether data were sampled from a Gaussian distribution. Pearson chi-square test and Fisher exact test were used for categorical variables, and the Student t-test and Mann-Whitney U statistics for continuous variables according to normality. Statistical analyses were performed using SPSS ver. 20.0 (IBM Co., Armonk, NY, USA). A two-sided p<0.05 was considered to indicate significant difference.

RESULTS

Table 1 shows the comparison of clinicopathologic features between non-massive and massive lymphatic ascites in 163 patients with gynecologic cancers who received laparoscopic pelvic and para-aortic lymphadenectomy before introducing INLAG. The median age of all patients was 49.0 years (range, 24.0 to 75.0 years). The indications for laparoscopic retroperitoneal lymphadenectomy included ovarian cancer (n=2), uterine cervical cancer (n=68), endometrial cancer (n=89), and uterine sarcoma (n=4). Microscopically, metastatic carcinoma in LNs was detected in four patients (2.5%) with uterine cervical cancer. In pre-INLAG group (n=163), four patients (2.5%) developed massive lymphatic ascites postoperatively. After starting an oral diet on the postoperative days 3 to 5, the drainage fluid became yellowish and milky and the amount of fluid drainage increased to 850 to 1,200 mL/day. All cases with massive lymphatic ascites were resolved by conservative treatments including a dietary modification, total parenteral nutrition, and octreotide therapy. The duration of pelvic drainage was 30, 32, 29, and 63 days, respectively. Overall, leg lymphedema (CTCAE grades 1 to 2) occurred in four patients (2.5%). Five patients (3.1%) required intravenous antibiotics and percutaneous catheter drainage due to infected lymphocele. Four patients (2.5%) developed postoperative massive lymphatic ascites. No significant differences were observed for age, body mass index, primary sites of gynecologic malignancies, the number of harvested pelvic and para-aortic LNs, LN metastasis, the level of



 Table 1. Comparison of clinicopathologic features between non-massive and massive lymphatic ascites in 163 patients with gynecologic cancers who received

 laparoscopic pelvic and para-aortic lymphadenectomy before introducing intranodal lymphangiography

Variable	Massive lymphatic ascites		p-value
	No (n=159)	Yes (n=4)	·
Age (continuous)	49.0 (24.0-75.0)	50.5 (48.0-61.0)	0.359
Body mass index (continuous)	23.5 (21.3-31.1)	23.5 (22.1-24.6)	0.743
Surgeon			0.988
A	44 (97.8)	1 (2.2)	
В	85 (97.7)	2 (2.3)	
С	17 (94.4)	1 (5.6)	
D	13	0	
Primary site			0.766
Ovary	2	0	
IC1	2	0	
Uterine cervix	66 (97.1)	2 (2.9)	
IB1	59	2	
IB2	7	0	
Endometrium	87 (97.8)	2 (2.2)	
IA	75	2	
IB	8	0	
II	4	0	
Uterine sarcoma	4	0	
IA	1	0	
IB	3	0	
Pelvic LN count (continuous)	20.0 (6.0-51.0)	25.5 (19.0-45.0)	0.158
Para-aortic LN count (continuous)	7.0 (1.0-26.0)	8.5 (6.0-12.0)	0.451
N metastasis	3 (1.9)	1 (25.0)	0.095
Level of PALND	0 ()	. (2010)	>0.999
IMA	149 (97.4)	4 (2.6)	
Renal vein	10	0	
Medical disease		, i i i i i i i i i i i i i i i i i i i	
No	136 (99.3)	1 (0.7)	
Hypertension	13	0	
Diabetes mellitus	10	0	
Liver cirrhosis	0	3	
Leg lymphedema	4 (2.5)	0	>0.999
Grade 1	1	0	/0.000
Grade 2	3	0	
Infected lymphocele	5 (3.1)	0	>0.999
Duration of pelvic drain (day)	11.0 (5.0-25.0)	31.0 (29.0-63.0)	0.001
Hospital stay (day)	13.0 (6.0-28.0)	34.0 (30.0-65.0)	0.001
Follow-up (mo)	45.0 (3.0-113.0)	34.5 (3.0-87.0)	0.707

Values are presented as median (range) or number (%).

IMA, inferior mesenteric artery; LN, lymph node; PALND, para-aortic lymph node dissection.

para-aortic LN dissection, the incidence of leg lymphedema and infected lymphocele, and the duration of follow-up. There was no significant difference in the incidence of postoperative massive lymphatic ascites among the four surgeons. There were significant differences in the duration of pelvic drainage (median value, 11.0 days vs. 31.0 days, p=0.001) and hospital stay (median value, 13.0 days vs. 34.0 days, p=0.001). Postoperative massive lymphatic ascites was associated with three cases of liver cirrhosis (p<0.001).

Table 2 shows the clinicopathologic characteristics of 71 patients with gynecologic cancers who received laparoscopic/robotic pelvic and para-aortic lymphadenectomy after introducing INLAG. The median age was 50.0 years (range, 22.0 to 72.0 years). Also, retroperitoneal lymphadenectomy was performed by the same four surgeons. The indications for laparoscopic/robotic retroperitoneal lymphadenectomy included ovarian cancer (n=11), uterine cervical cancer (n=12), endometrial cancer (n=47), and uterine sarcoma (n=1). The



Table 2. Clinicopathologic characteristics of 71 patients with gynecologic cancers who received laparoscopic/robotic pelvic and para-aortic lymphadenectomy after introducing intranodal lymphangiography

Characteristic	Value
Age (yr)	50.0 (22.0-72.0)
Body mass index (kg/m²)	23.6 (21.5-27.1)
Surgeon	
A	18 (25.4)
В	38 (53.5)
C	7 (9.9)
D	8 (11.3)
Surgical approach	
Laparoscopy	66 (93.0)
Robot	5 (7.0)
Primary site/FIGO stage	
Ovary	11 (15.5)
IA	4
IC1	7
Uterine cervix	12 (16.9)
IB1	12
Endometrium	47 (66.2)
IA	30
IB	3
ll	7
IIIA/IIIB	1
IIIB	4
IIIC1	2
Uterine sarcoma	1 (1.4)
IA	1
Pelvic LN count	20.0 (6.0-45.0)
Para-aortic LN count	9.5 (1.0-52.0)
_N metastasis	2 (2.8)
Level of PALND	
IMA	55 (77.5)
Renal vein	16 (22.5)
Patients who received INLAG	18 (25.4)
Repeat INLAG	1 (5.6)
INLAG-related complications	
Inguinal pain required rescue analgesic	3 (16.7)
Fever	0
Vessel or bowel injury	0
Leg lymphedema	1 (1.4)
Grade 1	1
Grade 2	0
nfected lymphocele	0
Duration of pelvic drain (day)	10.0 (4.0-28.0)
Hospital stay (day)	12.0 (5.0-35.0)
Follow-up (mo)	10.0 (1.0-18.0)

Values are presented as median (range) or number (%). Leg lymphedema was classified according to the CTCAE version 4.0.

FIGO, International Federation of Gynecology and Obstetrics; IMA, inferior mesenteric artery; INLAG, intranodal lymphangiography; LN, lymph node; PALND, para-arotic lymph node dissection.

two patients (2.8%) had microscopic metastases in LNs. In June 2014, we first performed INLAG with glue embolization on postoperative day 28 in a patient with massive lymphatic ascites after failure of conservative measures. The interval between INLAG and pelvic drain removal was 6 days. After successful treatment for massive lymphatic ascites, the procedure was performed in 17 patients with the mean lymphatic leakage exceeding 500 mL/day 7 to 14 days after lymphadenectomy. The mean volume of the lymphatic leakage before INLAG ranged between 520 and 1,500 mL/day. After INLAG, the lymphatic drainage fluid appeared clear and the mean lymphatic drainage volume was <300 mL/day irrespective of oral diet (**Fig. 2A**). Among 18 patients who received INLAG, 17 patients had pelvic drain removed within 7 days after INLAG (**Fig. 2B**). Overall, 18 patients (25.4%) received INLAG with



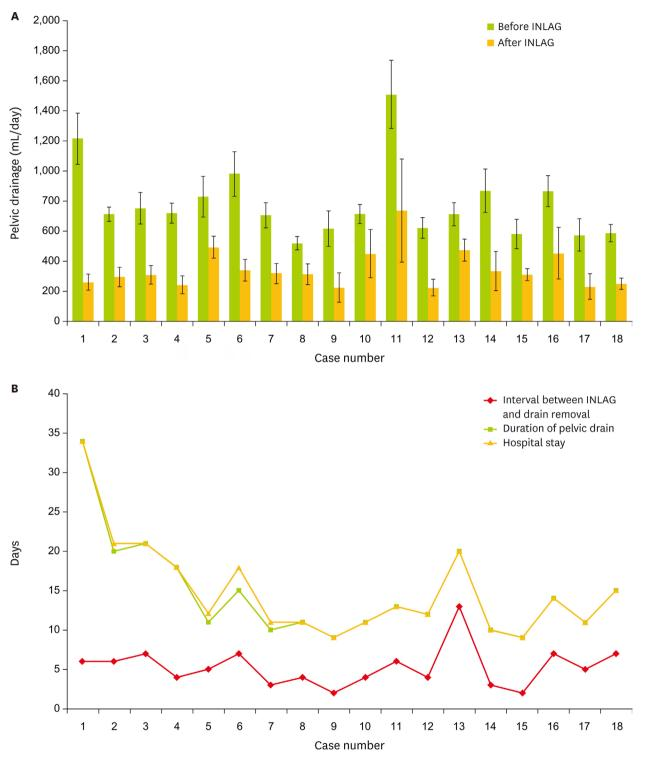

Fig. 2. (A) The changes in the mean pelvic drainage volume before and after the intranodal lymphangiography (INLAG). (B) Clinical courses in 18 patients with lymphatic leakage who received intranodal lymphangiography.

glue embolization. Among 18 patients who received INLAG, one patient had a persistent lymphatic leakage above 900 mL/day. She underwent repeat INLAG with ethiodized oil injection into the inguinal and pelvic lymphatics. The mean lymphatic drainage volume was <300 mL/day 3 days after repeat INLAG. There were no INLAG-related major complications



Table 3. Comparison of surgical features and clinical courses between pre-intranodal lymphangiography group (n=163) and post-intranodal lymphangiography group (n=71)

Variable	Pre-INLAG group (n=163)	Post-INLAG group (n=71)	p-value
Age (yr)	49.0 (24.0-75.0)	50.0 (22.0-72.0)	0.280
Body mass index (kg/m²)	23.5 (21.3-31.1)	23.6 (21.5-27.1)	0.851
Surgeon			0.890
A	45 (27.6)	18 (25.4)	
В	87 (53.4)	38 (53.5)	
С	18 (11.0)	7 (9.9)	
D	13 (8.0)	8 (11.3)	
rimary site			<0.001
Ovary	2 (1.2)	11 (15.5)	
Uterine cervix	68 (41.7)	12 (16.9)	
Endometrium	89 (54.6)	47 (66.2)	
Uterine sarcoma	4 (2.5)	1 (1.4)	
Pelvic LN count	· · ·		0.702
Mean±SD	22.1±9.1	22.1±10.6	
Median (range)	20.0 (6.0-51.0)	20.0 (6.0-45.0)	
ara-aortic LN count	· · · · ·		<0.001
Mean±SD	8.0±4.5	13.1±10.4	
Median (range)	7.0 (1-26.0)	9.5 (1.0-52.0)	
evel of PALND	· · · ·	· · ·	<0.001
IMA	153 (93.9)	55 (77.5)	
Renal vein	10 (6.1)	16 (22.5)	
eg lymphedema	4 (2.5)	1 (1.4)	>0.999
Grade 1	1	1	
Grade 2	3	0	
nfected lymphocele	5 (3.1)	0	0.326
ouration of pelvic drain (day)	, , , , , , , , , , , , , , , , , , ,		0.001
Mean±SD	13.2±6.3	10.9±4.2	
Median (range)	11.0 (5.0-63.0)	10.0 (4.0-28.0)	
lospital stay (day)			0.001
Mean±SD	15.2±6.6	12.6±4.7	
Median (range)	14.0 (6.0-65.0)	12.0 (5.0-35.0)	
ollow-up (mo)		()	<0.001
Mean±SD	44.6±22.1	9.1±4.4	
Median (range)	45.0 (3.0-113.0)	10.0 (1.0-18.0)	
NLAG	0	18 (25.0)	<0.001

Values are presented as median (range) or number (%).

IMA, inferior mesenteric artery; INLAG, intranodal lymphangiography; LN, lymph node; PALND, para-arotic lymph node dissection.

including vessel or bowel injuries. Rescue analgesia such as ketorolac tromethamine (30 mg) was administered intravenously to three patients (16.7%) who received INLAG with glue embolization. There were one leg (1.4%) lymphedema (CTCAE grade 1). There was no infected lymphocele. The median duration of pelvic drainage and hospital stay was 10.0 days (range, 4.0 to 28.0 days) and 12.0 days (range, 5.0 to 35.0 days), respectively.

Table 3 presents the comparative data of surgical features and clinical courses between pre-INLAG group (n=163) and post-INLAG group (n=71). Although primary sites of gynecologic malignancies were significantly different (ovarian cancer, 1.2% vs. 15.5%; uterine cervical cancer, 41.7% vs. 16.9%; endometrial cancer, 54.6% vs. 66.2%; uterine sarcoma, 2.5% vs. 1.4%), para-aortic lymphadenectomy in post-INLAG group was performed at higher level of para-aortic LN (renal vein) and patients in post-INLAG group had more para-aortic LNs retrieved, compared to those in pre-INLAG group (level of renal vein, 22.5% vs. 6.1%, p<0.001; para-aortic LN count, 13.1 vs. 8.0, p=0.001). However, the mean duration of pelvic drainage and hospital stay decreased after the introduction of INLAG (13.2 days vs. 10.9 days, p=0.002; 15.2 days vs. 12.6 days, p=0.001). There was no recurrence of postoperative massive lymphatic ascites after this procedure.



DISCUSSIONS

Two reports evaluated the incidence and risk factors of lymphatic ascites in patients with gynecologic cancers who received pelvic and/or para-aortic lymphadenectomy [3,4]. Han et al. [3] calculated an incidence of 0.17% in 4,119 patients after laparotomic lymphadenectomy (0.32% in the para-aortic lymphadenectomy group vs. 0.077% in the pelvic lymphadenectomy group). Zhao et al. [4] found that the incidence of lymphatic ascites after laparoscopic lymphadenectomy was 0.9% (4.08% in the para-aortic lymphadenectomy group vs. 0.35% in the pelvic lymphadenectomy group). Both studies supported the view that the higher incidence of lymphatic ascites may be related to para-aortic lymph node dissection. However, few reports are available about massive lymphatic ascites after laparoscopic pelvic and para-aortic lymphadenectomy. We found an incidence of massive lymphatic ascites of 2.5%, which is higher than that of previous reports. The higher incidence may be associated with energy devices including monopolar coagulation and ultrasonically activated shears. In addition, all 163 patients in pre-INLAG group received para-aortic lymphadenectomy as well as pelvic lymphadenectomy.

We analyzed several risk factors associated with postoperative massive lymphatic ascites. There were no relationships between the number of retrieved LNs and the incidence of massive lymphatic ascites. Moreover, massive lymphatic ascites was not associated with the level of para-aortic lymphadenectomy. Postoperative massive lymphatic ascites was related to certain medical conditions including liver cirrhosis and heart failure. The majority of patients who present with ascites have underlying medical conditions including cirrhosis, heart failure, tuberculosis, and pancreatitis [2]. Thus, the major factors contributing to ascites formation are splanchnic vasodilatation with arterial underfilling in liver cirrhosis and reduced cardiac output in heart failure, and ascites may be exacerbated by lymphadenectomy in these patients. In pre-INLAG group, four patients presented with massive lymphatic ascites. Among these patients, three patients had chronic medical conditions (two hepatitis B virus related-cirrhosis and one alcoholic liver cirrhosis). In post-INLAG group, one patient with congestive heart failure also showed massive lymphatic ascites despite conservative managements for 4 weeks. Therefore, certain medical conditions that cause reduced effective circulating volume may be associated with massive lymphatic ascites after retroperitoneal lymphadenectomy.

Conservative treatment of lymphatic ascites is a dietary modification including low-fat diet with medium-chain triglycerides. The success rate of a dietary modification is reportedly 60% to 80% and treatment should be continued for at least 3 weeks if clinical improvement is acquired [2,13-15]. Moreover, this dietary modification should be maintained for several months after resolution of lymphatic ascites [13,16]. Also, somatostatin and its analogue (octreotide) have been used to decrease lymph production. The responses were evident in under 72 hours. However, the optimal duration of somatostatin or octreotide therapy is considered to be 1 to 2 weeks and various success rates have been reported [17-19]. In this study, a medium-chain triglyceride diet and total parenteral nutrition were continued for at least 3 weeks. In addition, three doses of 100 µg octreotide acetate were administered subcutaneously a day for a minimum of 7 days. Although the first three cases with massive lymphatic ascites were resolved by a dietary modification, total parenteral nutrition, and octreotide therapy, the duration of conservative managements was approximately 3 to 4 weeks. The fourth patient with severe liver cirrhosis did not respond to conservative treatments, developed a bacterial peritonitis, and was admitted to the intensive care unit.



The amount of lymphatic ascites was more than >2,000 mL/day and the duration of hospital stay was 65 days. Before retroperitoneal lymphadenectomy, therefore, the underlying medical condition related to the reduced effective circulating volume, such as liver cirrhosis, nephrotic syndrome, and heart failure, should be meticulously evaluated.

In post-INLAG group, one patient with congestive heart failure showed massive lymphatic ascites. We first performed ultrasound-guided INLAG with glue embolization of pelvic lymphatic leakage site since conservative treatments were not effective. The interval between INLAG and pelvic drain removal was 7 days. Pedal LAG using ethiodized oil completely occluded lymphatic leakage in 70% of patients when the lymphatic drainage volume was <500 mL/day [20]. However, this procedure is both time-consuming and technically challenging and could not be easily replicated by other interventional radiologists. Recently, Rajebi et al. [6] showed that ultrasound-guided puncture of an inguinal lymph node could be used to treat the leaking lymphatic channels. Until now, ultrasound-guided INLAG with thoracic duct embolization has been used to treat postoperative chylothorax [6-8]. We employed this technique to treat massive lymphatic ascites after retroperitoneal lymphadenectomy. After successful treatment for massive lymphatic ascites, we performed INLAG in 17 patients with the mean lymphatic leakage exceeding 500 mL/day 7 to 14 days after retroperitonal lymphadenectomy. After INLAG with glue embolization, the lymphatic drainage fluid appeared clear and the mean lymphatic drainage volume was <300 mL/day irrespective of oral diet. Among 18 patients who received INLAG, 17 patients had pelvic drain removed within 7 days after INLAG. In addition, the mean duration of pelvic drainage and hospital stay decreased after the introduction of INLAG. Injured lymphatic channels during retroperitonal lymphadenectomy are transiently adhered and healed by the surrounding tissues. However, failure to heal these channels results in delayed leakage from them [2]. INLAG with glue embolization may enhance the closure of leaking lymphatic channels. Therefore, this procedure may decrease the incidence of lymphocele including infected lymphocele and be an alternative treatment options for massive lymphatic ascites after retroperitoneal lymphadenectomy. However, it is necessary to define the indication of this procedure through future studies on validating our initial experience of ultrasound-guided INLAG with glue embolization in patient with massive lymphatic ascites after retroperitoneal lymphadenectomy.

Lymph node status is important in determining prognosis in endometrial/cervical cancer and may influence the decision to administer adjuvant treatment [21,22]. However, complete lymphadenectomy is associated with surgical morbidity including prolonged operative time, lymphatic ascites, vessel injury, and leg lymphedema [4,23]. Recently, several studies reported that sentinel node mapping with indocyanine green shows a consistently higher overall detection (94%) [24-28]. In addition, the updated 2014 NCCN (National Comprehensive Cancer Network) guidelines state that sentinel lymph node mapping may be considered as part of the surgical staging in apparent stage I endometrial cancer. Thus, if sentinel node mapping becomes the standard of care in the management of endometrial/ cervical cancer, lymphadenectomy-related complications will be reduced. However, we should perform systematic lymphadenectomy in some patients with presumed higher stage gynecologic cancers. Therefore, we suggest that INLAG with glue embolization may be a treatment option for managing massive lymphatic ascites after lymphadenectomy.



Our study had some limitations inherent in the retrospective nature of its design. First, multivariate analysis did not identify independent risk factors for postoperative massive lymphatic ascites because the sample size was small and the follow-up period was relatively short to make any conclusive remarks on these results. Secondly, INLAG cannot be used to treat massive lymphatic ascites when the lymphatic injury is at the level of cisterna chyli and above after para-aortic lymphadenectomy up to the level of renal vein since lymphatics act as a one-way drainage system and INLAG cannot access to the leaking site above the external iliac lymphatic channel. Thirdly, we could not evaluate the real incidence of massive lymphatic ascites in post-INLAG group because of early intervention. It is necessary to evaluate the indication and the timing of INLAG in patients who show postoperative massive lymphatic ascites. Lastly, meta-analysis findings showed that the pelvic drain placement is associated with a higher risk of symptomatic lymphocele formation when the pelvic peritoneum is left open [29]. In this study, however, pelvic drain was routinely placed into the peritoneal cavity, which may result in lymphocele formation and prolong the hospital stay. Also, lymphatic leakage may be spontaneously healed by the surrounding tissues even without a pelvic drain.

In conclusion, underlying medical conditions related to the reduced effective circulating volume, such as liver cirrhosis, nephrotic syndrome, and heart failure, should be meticulously evaluated before retroperitoneal lymphadenectomy in gynecologic cancer patients. INLAG with glue embolization can be used to identify and treat the leaking lymphatic channels, especially pelvic lymphatic leakage, in patients with massive lymphatic ascites after retroperitoneal lymphadenectomy in gynecologic cancers. Therefore, this procedure may be an alternative treatment options for massive lymphatic ascites after retroperitoneal lymphadenectomy. However, future studies are needed to determine the indication of this procedure.

REFERENCES

- Frey MK, Ward NM, Caputo TA, Taylor J, Worley MJ Jr, Slomovitz BM. Lymphatic ascites following pelvic and paraaortic lymphadenectomy procedures for gynecologic malignancies. Gynecol Oncol 2012;125:48-53.
 PUBMED | CROSSREF
- 2. Aalami OO, Allen DB, Organ CH Jr. Chylous ascites: a collective review. Surgery 2000;128:761-78. PUBMED | CROSSREF
- Han D, Wu X, Li J, Ke G. Postoperative chylous ascites in patients with gynecologic malignancies. Int J Gynecol Cancer 2012;22:186-90.
 PUBMED | CROSSREF
- Zhao Y, Hu W, Hou X, Zhou Q. Chylous ascites after laparoscopic lymph node dissection in gynecologic malignancies. J Minim Invasive Gynecol 2014;21:90-6.
 PUBMED I CROSSREF
- Kinmonth JB, Taylor GW. Chylous reflux. BMJ 1964;1:529-32.
 PUBMED | CROSSREF
- Rajebi MR, Chaudry G, Padua HM, Dillon B, Yilmaz S, Arnold RW, et al. Intranodal lymphangiography: feasibility and preliminary experience in children. J Vasc Interv Radiol 2011;22:1300-5.
 PUBMED | CROSSREF
- Nadolski GJ, Itkin M. Feasibility of ultrasound-guided intranodal lymphangiogram for thoracic duct embolization. J Vasc Interv Radiol 2012;23:613-6.
 PUBMED L CROSSREF
- Parvinian A, Mohan GC, Gaba RC, Saldanha DF, Knuttinen MG, Bui JT, et al. Ultrasound-guided intranodal lymphangiography followed by thoracic duct embolization for treatment of postoperative bilateral chylothorax. Head Neck 2014;36:E21-4.
 PUBMED | CROSSREF



- Kong TW, Lee KM, Cheong JY, Kim WY, Chang SJ, Yoo SC, et al. Comparison of laparoscopic versus conventional open surgical staging procedure for endometrial cancer. J Gynecol Oncol 2010;21:106-11.
 PUBMED | CROSSREF
- Yoon JH, Yoo SC, Kim WY, Chang SJ, Chang KH, Ryu HS. Para-aortic lymphadenectomy in the management of preoperative grade 1 endometrial cancer confined to the uterine corpus. Ann Surg Oncol 2010;17:3234-40.
 PUBMED | CROSSREF
- Staats BA, Ellefson RD, Budahn LL, Dines DE, Prakash UB, Offord K. The lipoprotein profile of chylous and nonchylous pleural effusions. Mayo Clin Proc 1980;55:700-4.
 PUBMED
- Kim HY, Kim JW, Kim SH, Kim YT, Kim JH. An analysis of the risk factors and management of lymphocele after pelvic lymphadenectomy in patients with gynecologic malignancies. Cancer Res Treat 2004;36:377-83.
 PUBMED | CROSSREF
- Baniel J, Foster RS, Rowland RG, Bihrle R, Donohue JP. Complications of post-chemotherapy retroperitoneal lymph node dissection. J Urol 1995;153:976-80.
- 14. Combe J, Buniet JM, Douge C, Bernard Y, Camelot G. Chylothorax and chylous ascites following surgery of an inflammatory aortic aneurysm. Case report with review of the literature. J Mal Vasc 1992;17:151-6. PUBMED
- Takeuchi S, Kinoshita H, Terasawa K, Minami S. Chylous ascites following operation for para-aortic lymph node dissection in a patient with cervical cancer. Int J Gynecol Cancer 2006;16 Suppl 1:418-22.
 PUBMED | CROSSREF
- 16. Leibovitch I. Postoperative chylous ascites--the urologist's view. Drugs Today (Barc) 2002;38:687-97. PUBMED | CROSSREF
- Manolitsas TP, Abdessalam S, Fowler JM. Chylous ascites following treatment for gynecologic malignancies. Gynecol Oncol 2002;86:370-4.
 PUBMED | CROSSREF
- Leibovitch I, Mor Y, Golomb J, Ramon J. The diagnosis and management of postoperative chylous ascites. J Urol 2002;167:449-57.
 PUBMED | CROSSREF
- 19. Kim EA, Park H, Jeong SG, Lee C, Lee JM, Park CT. Octreotide therapy for the management of refractory chylous ascites after a staging operation for endometrial adenocarcinoma. J Obstet Gynaecol Res 2014;40:622-6.

PUBMED | CROSSREF

- Alejandre-Lafont E, Krompiec C, Rau WS, Krombach GA. Effectiveness of therapeutic lymphography on lymphatic leakage. Acta Radiol 2011;52:305-11.
 PUBMED | CROSSREF
- Takeda N, Sakuragi N, Takeda M, Okamoto K, Kuwabara M, Negishi H, et al. Multivariate analysis of histopathologic prognostic factors for invasive cervical cancer treated with radical hysterectomy and systematic retroperitoneal lymphadenectomy. Acta Obstet Gynecol Scand 2002;81:1144-51.
 PUBMED | CROSSREF
- Gilani S, Anderson I, Fathallah L, Mazzara P. Factors predicting nodal metastasis in endometrial cancer. Arch Gynecol Obstet 2014;290:1187-93.
 PUBMED | CROSSREF
- Abu-Rustum NR, Alektiar K, Iasonos A, Lev G, Sonoda Y, Aghajanian C, et al. The incidence of symptomatic lower-extremity lymphedema following treatment of uterine corpus malignancies: a 12-year experience at Memorial Sloan-Kettering Cancer Center. Gynecol Oncol 2006;103:714-8.
 PUBMED | CROSSREF
- Rossi EC, Ivanova A, Boggess JF. Robotically assisted fluorescence-guided lymph node mapping with ICG for gynecologic malignancies: a feasibility study. Gynecol Oncol 2012;124:78-82.
 PUBMED | CROSSREF
- Holloway RW, Bravo RA, Rakowski JA, James JA, Jeppson CN, Ingersoll SB, et al. Detection of sentinel lymph nodes in patients with endometrial cancer undergoing robotic-assisted staging: a comparison of colorimetric and fluorescence imaging. Gynecol Oncol 2012;126:25-9.
 PUBMED | CROSSREF
- Rossi EC, Jackson A, Ivanova A, Boggess JF. Detection of sentinel nodes for endometrial cancer with robotic assisted fluorescence imaging: cervical versus hysteroscopic injection. Int J Gynecol Cancer 2013;23:1704-11.
 PUBMED | CROSSREF



- Sinno AK, Fader AN, Roche KL, Giuntoli RL 2nd, Tanner EJ. A comparison of colorimetric versus fluorometric sentinel lymph node mapping during robotic surgery for endometrial cancer. Gynecol Oncol 2014;134:281-6.
 PUBMED | CROSSREF
- Jewell EL, Huang JJ, Abu-Rustum NR, Gardner GJ, Brown CL, Sonoda Y, et al. Detection of sentinel lymph nodes in minimally invasive surgery using indocyanine green and near-infrared fluorescence imaging for uterine and cervical malignancies. Gynecol Oncol 2014;133:274-7.
 PUBMED | CROSSREF
- 29. Charoenkwan K, Kietpeerakool C. Retroperitoneal drainage versus no drainage after pelvic lymphadenectomy for the prevention of lymphocyst formation in patients with gynaecological malignancies. Cochrane Database Syst Rev 2014;6:CD007387.
 PUBMED