Coronary Artery Fistula with a Giant Saccular Aneurysm Misdiagnosed as a Mediastinal Mass

Kyoung-Woo Seo, Jin-Sun Park

Department of Cardiology, Ajou University School of Medicine, Suwon 16499, Korea

To the Editor: An 85-year-old female with a history of chest blunt trauma three years ago was referred for the left mediastinal mass detected incidentally by chest radiography. The patient did not have any symptoms.

Chest radiography showed well-marginated mass with mediastinal wide base on the left cardiac border [Figure 1a]. Cardiac multidetector computed tomography showed coronary artery fistula (CAF) arising from the proximal left anterior descending artery with about 5-cm distal aneurysmal dilatation partially filled with thrombus. Another CAF arising from the proximal right coronary artery (RCA) with distal aneurysmal dilatation draining into the main pulmonary artery (MPA) trunk was also detected [Figure 1b and 1c]. Echocardiography showed a 5-cm large CAF filled with thrombus at the left lateral side of MPA. This CAF had about 3-mm defect at the posterior portion with systolic shunt

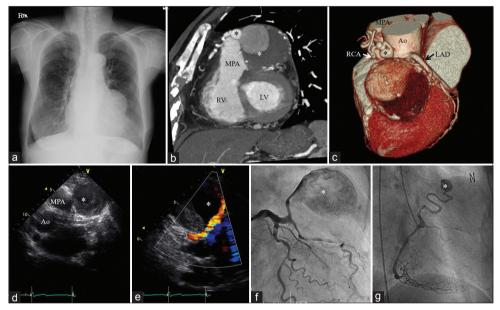

Figure 1: CAF with a giant saccular aneurysm. (a) Chest radiography showed mediastinal mass on the left cardiac border. (b and c) The cardiac computed tomography showed CAFs from proximal LAD artery with huge aneurysmal dilatation and from the proximal RCA. (d and e) Echocardiography showed huge CAF had systolic shunt flow, suggesting a connection with MPA. (f and g) Coronary angiography confirmed the CAFs originated from the first diagonal branch and the proximal RCA. *Aneurysm; LV: Left ventricle; RV: Right ventricle; Ao: Aorta; CAFs: Coronary artery fistulas; LAD: Left anterior descending; RCA: Right coronary artery; MPA: Main pulmonary artery.

flow and its peak velocity was 2.5 m/s, suggesting a connection with MAP trunk [Figure 1d and 1e]. Coronary angiography confirmed the CAF originated from the first diagonal branch with the saccular aneurysmal dilatation. In the left saccular aneurysm, turbulent flow was noted. The right saccular aneurysm of the CAF originated from the proximal RCA [Figure 1f and 1g]. Considering the potential risk

Access this article online	
Quick Response Code:	Website: www.cmj.org
	DOI: 10.4103/0366-6999.247202

Address for correspondence: Dr. Jin-Sun Park, Department of Cardiology, Ajou University School of Medicine, 164 Worldcup-ro, Yeongtong-gu, Suwon 16499, Korea E-Mail: lavioli@hanmail.net

This is an open access journal, and articles are distributed under the terms of the Creative Commons Attribution-NonCommercial-ShareAlike 4.0 License, which allows others to remix, tweak, and build upon the work non-commercially, as long as appropriate credit is given and the new creations are licensed under the identical terms.

 $\ensuremath{\mathbb{C}}$ 2018 Chinese Medical Journal $\ensuremath{\!\mid}\ensuremath{\!}$ Produced by Wolters Kluwer - Medknow

Revised: 30-07-2018 Edited by: Ning-Ning Wang How to cite this article: Seo KW, Park JS. Coronary Artery Fistula with a Giant Saccular Aneurysm Misdiagnosed as a Mediastinal Mass. Chin Med J 2018;131:3015-6. of aneurysm rupture due to its huge size, we decided percutaneous coil-embolization and CAF was successfully closed without any postprocedural complication.

The acquired form of CAF can be found in thoracic trauma and iatrogenic factors such as coronary angioplasty and endomyocardial biopsies.^[1] Shear stress due to increased flow velocity and turbulence may predispose a vessel to accelerated atherosclerosis and thrombosis, resulting in increased intraluminal pressure and formation of aneurysmal dilatation.^[2] Although acquired CAFs are often accompanied with aneurysmal dilatation, formation of a saccular aneurysm with diameter exceeding 50 mm is extremely rare.^[3]

We report a rare case of CAF with a giant saccular aneurysm misdiagnosed as a mediastinal mass due to its huge size. The present case implicated that CAF needs to be considered in patients with an abnormal mediastinal shadow on chest radiography, especially with a history of previous chest trauma.

Declaration of patient consent

The authors certify that they have obtained all appropriate patient consent forms. In the form, the patient has given her consent for

her images and other clinical information to be reported in the journal. The patient understands that her name and initial will not be published and due efforts will be made to conceal their identity, but anonymity cannot be guaranteed.

Financial support and sponsorship Nil.

Conflicts of interest

There are no conflicts of interest.

REFERENCES

- Cuenza LR, Comandante C, Gabitoya E, Razon TL. Right coronary artery fistula with giant pseudoaneurysm presenting as intrapericardial mass. J Cardiol Cases 2018;17:190-3. doi: 10.1016/j. jccase.2018.01.007.
- Challoumas D, Pericleous A, Dimitrakaki IA, Danelatos C, Dimitrakakis G. Coronary arteriovenous fistulae: A review. Int J Angiol 2014;23:1-0. doi: 10.1055/s-0033-1349162.
- Jeong EH, Kim BJ, Bang KB, So MS, Sung KC, Kim JT, et al. Saccular coronary artery aneurysm and fistula with organized thrombi. Korean Circ J 2013;43:127-31. doi: 10.4070/kcj.2013.43.2.127.