Editor's quiz: GI snapshot

Unusual stomach and duodenum mucosal changes in a kidney transplant patient after long-term peritoneal dialysis

CLINICAL PRESENTATION

A 33-year-old man presented with a 2-month history of dyspepsia and nausea. He had undergone kidney transplantation (KT) 22 years ago due to renal failure of unknown aetiology. He underwent peritoneal dialysis for 14 years due to recurrent renal failure. Fourteen months ago, he underwent a second KT from a living donor. After transplantation, he had been taking prednisolone and tacrolimus. Laboratory studies showed the following results: blood urea nitrogen, 11.0 mg/dL (normal range, 8.0–23.0 mg/dL); creatinine, 0.92 mg/dL (normal range, 8.6–10.2 mg/dL); total calcium, 11.1 mg/dL (normal range, 8.6–10.2 mg/dL); corrected calcium, 11.3 mg/dL; phosphate, 2.6 mg/dL (normal range,

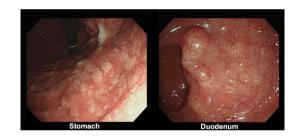

Figure 1 Gastric and duodenal lesions on oesophagogastroduodenoscopy.

 $2.5{-}4.5$ mg/dL) and alkaline phosphatase, $156\,U/L$ (normal range, $40{-}129\,U/L).$

Upper endoscopy was performed to evaluate the patient's nausea and dyspepsia. Multiple white flat plaques of various sizes and patch-like or nodule-like mucosal changes in a watermelon pattern were observed across the whole stomach. Small, shiny, white plaques were scattered across the bulb of the duodenum (figure 1). Biopsies were performed in the stomach and duodenum.

QUESTION

What is the most likely diagnosis?

See page 1425 for answer

Editor's quiz: GI snapshot

Unusual stomach and duodenum mucosal changes in a kidney transplant patient after long-term peritoneal dialysis

See page 1276 for question

ANSWER

Histological evaluation demonstrated basophilic amorphous deposits predominantly in the superficial lamina propria of the gastric mucosa. Ill-defined, clumpy nodules consisting of homogeneous, fine calcified granules were noted. Positive results on von Kossa staining confirmed that these were calcium deposits (figure 2). The same microscopic findings were identified in the duodenal bulb. Therefore, histopathological findings were consistent with the diagnosis of metastatic gastric and duodenal mucosal calcinosis.

Metastatic calcinosis is defined by calcium deposits on the mucosa of the GI tract due to elevated serum calcium levels.¹ The most common cause is the alteration in serum calcium and phosphate levels due to renal disease.² It is unclear how long electrolyte imbalance must be maintained to cause mucosal calcinosis. However, this patient exhibited persistent hypercalcaemia and hypophosphataemia

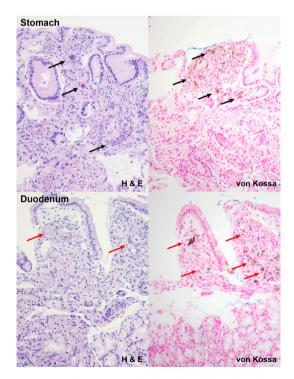

Figure 2 H&E and von Kossa stain showing calcium deposit.

for about a year after KT (before KT: total calcium, 9.3 mg/dL (corrected calcium, 9.6 mg/dL); phosphate, 4.8 mg/dL and parathyroid hormone, 203 pg/mL (normal range, 15–65 pg/mL)). There was no confirmed evidence of tertiary hyperparathyroidism at the pre-transplantation.

This alteration in serum electrolytes caused gastric and duodenal calcinosis, and the clinical prognosis of GI calcinosis was not clear. This is potentially fatal when the heart and lungs are involved.³ Thus, the endoscopists should consider the active evaluation if GI calcinosis is suspected in patients with long-term electrolyte imbalance.

Jin Roh,¹ Choong-Kyun Noh ⁰²

¹Pathology, Ajou University School of Medicine, Suwon, The Republic of Korea ²Gastroenterology, Ajou University School of Medicine, Suwon, The Republic of Korea

Correspondence to Dr Choong-Kyun Noh, Gastroenterology, Ajou University School of Medicine and Graduate School of Medicine, Suwon 16499, Gyeonggi-do, The Republic of Korea; cknoh23@gmail.com

Contributors JR contributed to editing images, reviewing the case and drafting the manuscript. C-KN contributed to drafting the manuscript and critically revising the manuscript. All the authors approved the final version of the article and agree to be accountable for all aspects of the work.

Funding The authors have not declared a specific grant for this research from any funding agency in the public, commercial or not-for-profit sectors.

Competing interests None declared.

Patient consent for publication Not required.

Provenance and peer review Not commissioned; externally peer reviewed.



Open access This is an open access article distributed in accordance with the Creative Commons Attribution Non Commercial (CC BY-NC 4.0) license, which permits others to distribute, remix, adapt, build upon this work non-commercially, and license their derivative works on different terms, provided the original work is properly cited, appropriate credit is given, any changes made indicated, and the use is non-commercial. See: http://creativecommons.org/licenses/by-nc/4.0/.

© Author(s) (or their employer(s)) 2022. Re-use permitted under CC BY-NC. No commercial re-use. See rights and permissions. Published by BMJ.



To cite Roh J, Noh C-K. *Gut* 2022;**71**:1425.

Received 3 February 2021 Revised 18 February 2021 Accepted 19 February 2021 Published Online First 2 March 2021

Gut 2022;71:1425. doi:10.1136/gutjnl-2021-324315

ORCID iD

Choong-Kyun Noh http://orcid.org/0000-0002-3607-8120

REFERENCES

- 1 Gorospe M, Fadare O. Gastric mucosal calcinosis: clinicopathologic considerations. Adv Anat Pathol 2007;14:224–8.
- 2 Wiech T, Hopfer H, Gaspert A, et al. Histopathological patterns of nephrocalcinosis: a phosphate type can be distinguished from a calcium type. Nephrol Dial Transplant 2012;27:1122–31.
- 3 Kuzela DC, Huffer WE, Conger JD, et al. Soft tissue calcification in chronic dialysis patients. Am J Pathol 1977;86:403.