http://dx.doi.org/10.3346/jkms.2013.28.8.1253 • J Korean Med Sci 2013; 28: 1253-1256



Intramedullary Spinal Cord Metastasis in Renal Cell Carcinoma: A Case Report of the Surgical Experience

Jeongill Park, Seok-Won Chung, Kyoung-Tae Kim, Dae-Chul Cho, Jeong-Hyun Hwang, Joo-Kyung Sung, and Dakeun Lee

Department of Neurosurgery, Kyungpook National University Hospital, Daegu, Korea

Received: 24 December 2012 Accepted: 3 April 2013

Address for Correspondence:
Seok-Won Chung, MD
Department of Neurosurgery, Kyungpook National University
Hospital, 130 Dongdeok-ro, Jung-gu, Daegu 700-721, Korea
Tel: +82.53-200-5647, Fax: +82.53-423-0504
E-mail: neurochung79@gmail.com

Intramedullary spinal cord metastasis (ISCM) from renal cell carcinoma (RCC) is rare manifestation and most of them are treated by adjuvant treatment modalities like radiotherapy. Despite the radio-resistance of RCC itself, focal radiotherapy has been preferred as the first-line treatment modality of ISCM from RCC and only a few cases underwent surgical treatment. We describe a case of ISCM from RCC, which underwent surgical excision and pathologically confirmed. A 44-yr-old man was presented with rapid deterioration of motor weakness during focal radiotherapy for ISCM from RCC. After the surgery for removal of the tumor mass and spinal cord decompression, his motor power was dramatically improved to ambulate by himself. We report the first published Korean case of ISCM from RCC confirmed pathologically and describe our surgical experience and his clinical characteristics.

Key Words: Intramedullary Spinal Cord Neoplasm; Metastasis; Renal Cell Carcinoma

INTRODUCTION

Although metastatic neoplasms of the spine are common, pure intramedullary spinal cord metastasis (ISCM) is a rare manifestation of systemic cancer, which indicates the occurrence of remote dissemination, and thus, the terminal phase of cancer (1-3). The most common primary tumors of ISCM are from the lung, breast and melanoma, which account for about three-fourth, but lymphoma, kidney, colon and thyroid are uncommon (4-6). There are only a few reports presenting ISCM originated from renal cell carcinoma which was histologically confirmed, and there is no report in Korea (7-9). We report a unique case of a patient with an ISCM originated from RCC who underwent surgery due to a rapid progression of paraparesis during focal radiotherapy.

CASE DESCRIPTION

A 44-yr-old male was diagnosed with renal cell carcinoma on the left kidney with lung metastasis and was treated by molecular target agent therapy (Sunitinib, 37.5 mg/day, per oral, 4/2 week scheduled) without surgery (Fig. 1). After 6 months later from a diagnosis of RCC, he presented rapid progressive paraparesis and both leg numbness. His motor power of both hip flexion was 3/5 (0; none, 5; normal) and other distal lower extremity was 4/5.

Magnetic resonance image (MRI) of the spine revealed intra-

medullary mass lesion on T12 level (Fig. 2). This lesion showed iso-signal intensity (SI) on T1 weighted images (T1WI) and high-SI on T2 weighted images (T2WI) with significant rim enhancement after gadolinium based contrast agent injection. Extensive edematous infiltration on intramedullary space which shows high SI on T2WI was checked up to the upper thoracic level.

Focal radiotherapy on the spine was initiated due to his refusal for surgery. Over the following 10 days during radiotherapy, his neurological deficit rapidly progressed to 2-3/5 on the right lower extremity and 0-1/5 on the left lower extremity. Under the umbilicus level (sensory dermatome level T10), all components of sensory, including pain, touch, vibration and temperature, were decreased and painful paresthesia on both lower extremities was checked. He also complained of urinary incontinence and decreased anal sphincter tone was checked on the neurological examination.

For the rapid progression of neurological deficit, emergency surgery was performed. Under the neural integrity monitoring (NIM-SPINE, Medtronic Sofamor Danek, USA), laminectomy of T10, T11, and T12 was performed. Under the intra-operative ultrasonographic view, mass lesion was confirmed near the T12 pedicle. After midline dural incision, arachnoid membrane was opened. For abnormal lesion was not checked on the surface of the spinal cord, posterior myelotomy through midline posterior sulcus was performed. After gentle dissection, soft and grayish colored tumor lesion distinguishable on microscopic view was checked. Microsurgical removal of the tumor with the use of

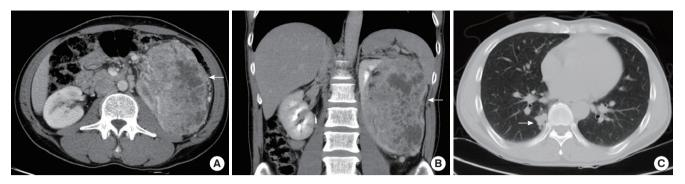

Fig. 1. Initial CT images of the patient. (A and B) Abdominal CT revealed a left renal cell carcinoma (arrow). (C) CT scan also revealed nodular metastasis on lung field (arrow).

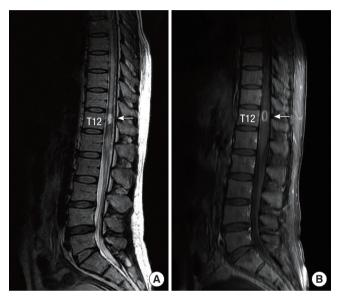

Fig. 2. Pre-operative T2-weighted and gadolinium enhanced T1-weighted lumbar MRI in the patient. (A) A T2-weighted MRI revealed increased T2 signal intensity (arrow) on T12 level and extensive edematous infiltration on intramedullary space. (B) Mass lesion (arrow) showed significant rim enhancement after gadolinium based contrast agent injection.

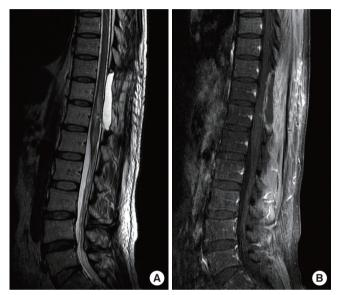

Fig. 3. Follow up MRI imaging after 2 months later from surgery. (A) A T2-weighted MRI (magnetic resonance image) revealed reduced both mass size and edematous infiltration on intramedullary space. (B) Tumor size was significantly reduced after gadolinium based contrast agent injection.

Cavitron Ultrasonic Aspirator (CUSA, Valleylab, USA) was performed. On the neural integrity monitoring, no abnormal signal change was checked during the whole operation.

After surgery, painful paresthesia of both lower extremities was immediately improved on the visual analogue scale (VAS) from 7 to 2. Significant improvement of motor power to selfambulation with walking stick was checked on an outpatient follow-up after 2 months later from surgery. Follow up MRI imaging after 2 months later from surgery, enhancing mass lesion was nearly total removed and edematous infiltration on T2WI was significantly reduced (Fig. 3).

On a histological examination, it was composed of nests of clear tumor cells with intermediate nuclear grade vascular meshwork and showed a strong cytoplasmic reaction within tumor cells in immunohistochemical staining for both cytokeratin and vimentin (Fig. 4).

On the neurological examination of 6 months from surgery,

the motor power of both lower limbs was improved to 3-4/5, and he could walk by himself with the assistant of a walking stick.

DISCUSSION

ISCM is rare and clinically affects only 0.1%-0.4% of all cancer patients (1, 2, 10). The most commonly described tumors in association with ISCM include lung cancer and breast cancer; on the other hand, RCC has been described to constitute about 4%-9% of the total number of ISCM (4-7). For the rarity of metastasis intramedullary, as well as the low incidence of itself, only a few cases of ISCM originated from RCC have been reported with histological confirmation in the literature (7-9, Table 1). To our best knowledge, this is the first published case report with histological confirmation in Korea.

There are several hypotheses to explain how to metastasize into the spinal cord parenchyma. Kalayci et al. (6) reviewed ar-

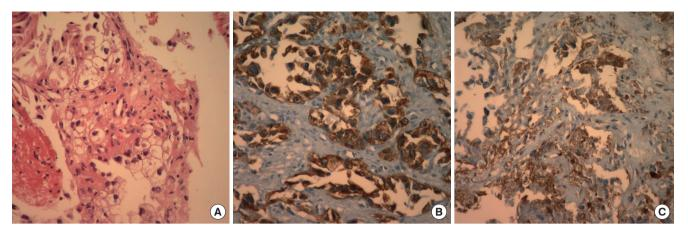

Fig. 4. Histopathologic and immunohistochemical staining findings for metastatic renal cell carcinoma. (A) The mass is composed of nests of clear tumor cells with intermediate nuclear grade and vascular meshwork (H&E stain, ×400). (B) Immunohistochemical staining for cytokeratin (C) and vimentin show a strong cytoplasmic reaction within tumor cells (×400).

Table 1. Summary of previous reported cases of ISCM from RCC

Author, year	Sex/age (yr)	Other RCC metastasis	Time to ISCM (months)	Location	Treatment to ISCM	Symptoms	Neurological interval change	Time to death after ISCM (months)
Schijns, 2000 (7)	F/70	Liver	0	C6-T1	Sugery	Brown-Sequard- syndrome	Improved	> 13
Fakih, 2001 (8)	F/56	Brain, Lung	0	C4	Radiotherapy	Paraparesis	Improved	6
Fakih, 2001 (8)	M/60	Brain, Lung	180	T1-2	Surgery and adjuvant Radiotherapy	Paraparesis	Improved	5
Fakih, 2001 (8)	F/68	-	2	T12	Radiotherapy	Paraparesis	Improved	18
Fakih, 2001 (8)	F/57	-	0	T2	Radiotherapy	Brown-Sequard- syndrome	Improved	6
Fakih, 2001 (8)	M/46	Brain, Lung	2	T5	Radiotherapy, interferon and cis-retinoic	Paraparesis	Progressed	6
Fakih, 2001 (8)	F/37	Lung	37	C2	Surgery	Arm weakness and pain	Improved	12
Donovan, 2006 (9)	F/41	Multiple bones	0	C4	Surgery	Brown-Sequard- syndrome	Progressed	6
Chung (this report)	M/44	Lung	6	T12	Surgery during Radio- therapy	Paraparesis	Improved	> 8

ticles and summarized them into 3 pathologic mechanisms. First, haematogeneous spread via the artery or vertebral venous plexus (Batson's venous plexus) is believed to account for most cases. Second, tumor cells originated from carcinomatous meningitis infiltrate into the Virchow-Robin spaces of the vessels, penetrate the pial membrane and invade the spinal cord parenchyma. The third mechanism is direct invasion from contiguous structures. In our case, considering the high incidence of anastomosis between the left renal vein and the vertebral venous plexus, hematogenous spread can be a reasonable mechanism (10).

Treatment modalities for ISCM include radiotherapy, surgery, and chemotherapy. The modality of treatment should be decided by clinical and neurological status. Focal radiotherapy has been accepted for an effective treatment modality for ISCM with arresting tumor growth and preventing further neurological deficit (11). However, the efficacy of radiotherapy may be limited to radio-sensitive tumors, such as small cell lung cancer,

breast cancer, and lymphoma. These radio-sensitive tumors are most frequently found as the origin of ISCM (4-6). Previous reports favoring radiation therapy are somewhat biased as their clinical elements mainly consist of these radio-sensitive tumors. Despite the radio-resistance of RCC itself, focal radiotherapy has been preferred for the first-line treatment modality of ISCM from RCC due to the absence of effective systemic therapy for metastatic RCC and short life expectancy which estimated at 3 to 9 months (3, 12). However, in selected cases with solitary lesion and rapidly progressing neurological deficits but incomplete, surgical management can be an effective salvage procedure. In our case, despite the focal radiotherapy, his neurological symptom was rapidly deteriorated, but improved after surgery.

Our case indicates that the ISCM, despite the extremely rare incidence, is a considerable pathology in patients with RCC. Additionally, our case emphasizes the importance of surgical management as a salvage option in cases with progressive neu-



rological deficit, especially for the patients with radio-resistant primary tumor, such as RCC.

In conclusion, we report a case of ISCM originated from RCC that was removed successfully by a surgical procedure. This is the first published Korean case, to our best knowledge, which shows an ISCM from RCC with histological report via surgery.

REFERENCES

- 1. Edelson RN, Deck MD, Posner JB. Intramedullary spinal cord metastases: clinical and radiographic findings in nine cases. Neurology 1972; 22: 1222-31.
- 2. Jellinger K, Kothbauer P, Sunder-Plassmann E, Weiss R. Intramedullary spinal cord metastases. J Neurol 1979; 220: 31-41.
- 3. Grem JL, Burgess J, Trump DL. Clinical features and natural history of intramedullary spinal cord metastasis. Cancer 1985; 56: 2305-14.
- 4. Moffie D, Stefanko SZ. Intramedullary metastasis. Clin Neurol Neurosurg 1980; 82: 199-202.
- 5. Connolly ES Jr, Winfree CJ, McCormick PC, Cruz M, Stein BM. Intramedullary spinal cord metastasis: report of three cases and review of the literature. Surg Neurol 1996; 46: 329-37.

- 6. Kalayci M, Cağavi F, Gül S, Yenidünya S, Açikgöz B. Intramedullary spinal cord metastases: diagnosis and treatment - an illustrated review. Acta Neurochir (Wien) 2004; 146: 1347-54.
- 7. Schijns OE, Kurt E, Wessels P, Luijckx GJ, Beuls EA. Intramedullary spinal cord metastasis as a first manifestation of a renal cell carcinoma: report of a case and review of the literature. Clin Neurol Neurosurg 2000; 102: 249-54.
- 8. Fakih M, Schiff D, Erlich R, Logan TF. Intramedullary spinal cord metastasis (ISCM) in renal cell carcinoma: a series of six cases. Ann Oncol 2001 12 1173-7
- 9. Donovan DJ, Freeman JH. Solitary intramedullary spinal cord tumor presenting as the initial manifestation of metastatic renal cell carcinoma: case report. Spine (Phila Pa 1976) 2006; 31: E460-3.
- 10. Mosnier H, Calmat A, Leguerrier A, Cabrol C. Study of anastomoses between the left renal vein and the internal vertebral plexus. Bull Assoc Anat (Nancy) 1977; 61: 237-41.
- 11. Schiff D, O'Neill BP. Intramedullary spinal cord metastases: clinical features and treatment outcome. Neurology 1996; 47: 906-12.
- 12. Dunne JW, Harper CG, Pamphlett R. Intramedullary spinal cord metastases: a clinical and pathological study of nine cases. Q J Med 1986; 61: 1003-20